

Chlamydia trachomatis in Cervical Lymph Node of Man with Lymphogranuloma Venereum, Croatia 2014

Technical Appendix.



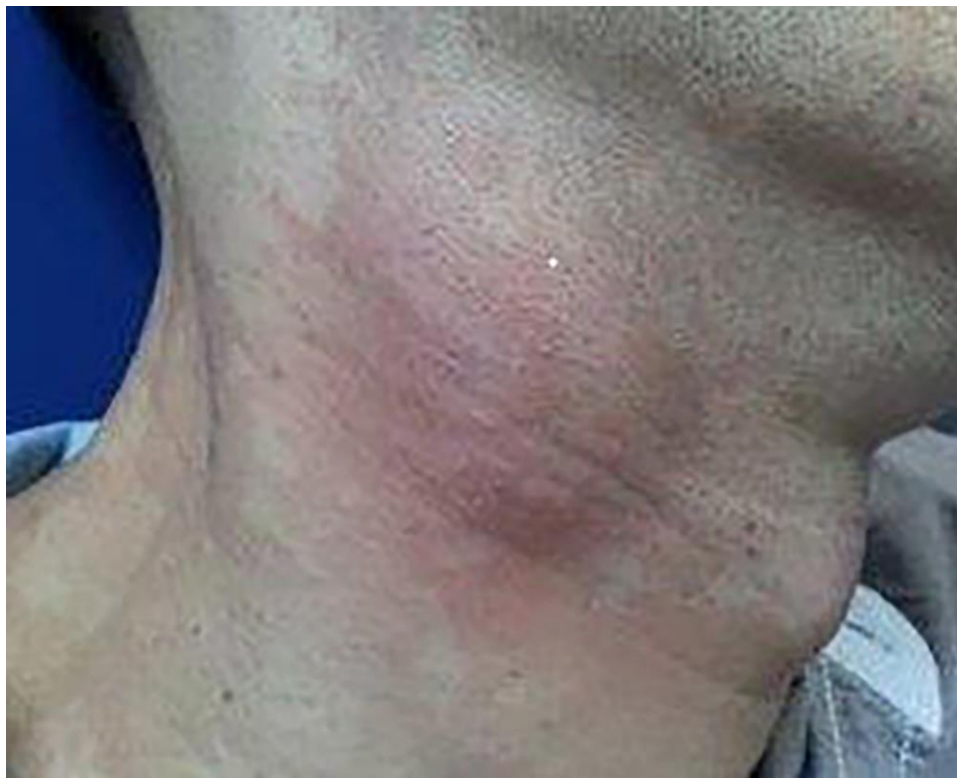

Technical Appendix Figure. Right cervical lymphadenopathy in 48-year-old man with lymphogranuloma venereum, Croatia 2014.